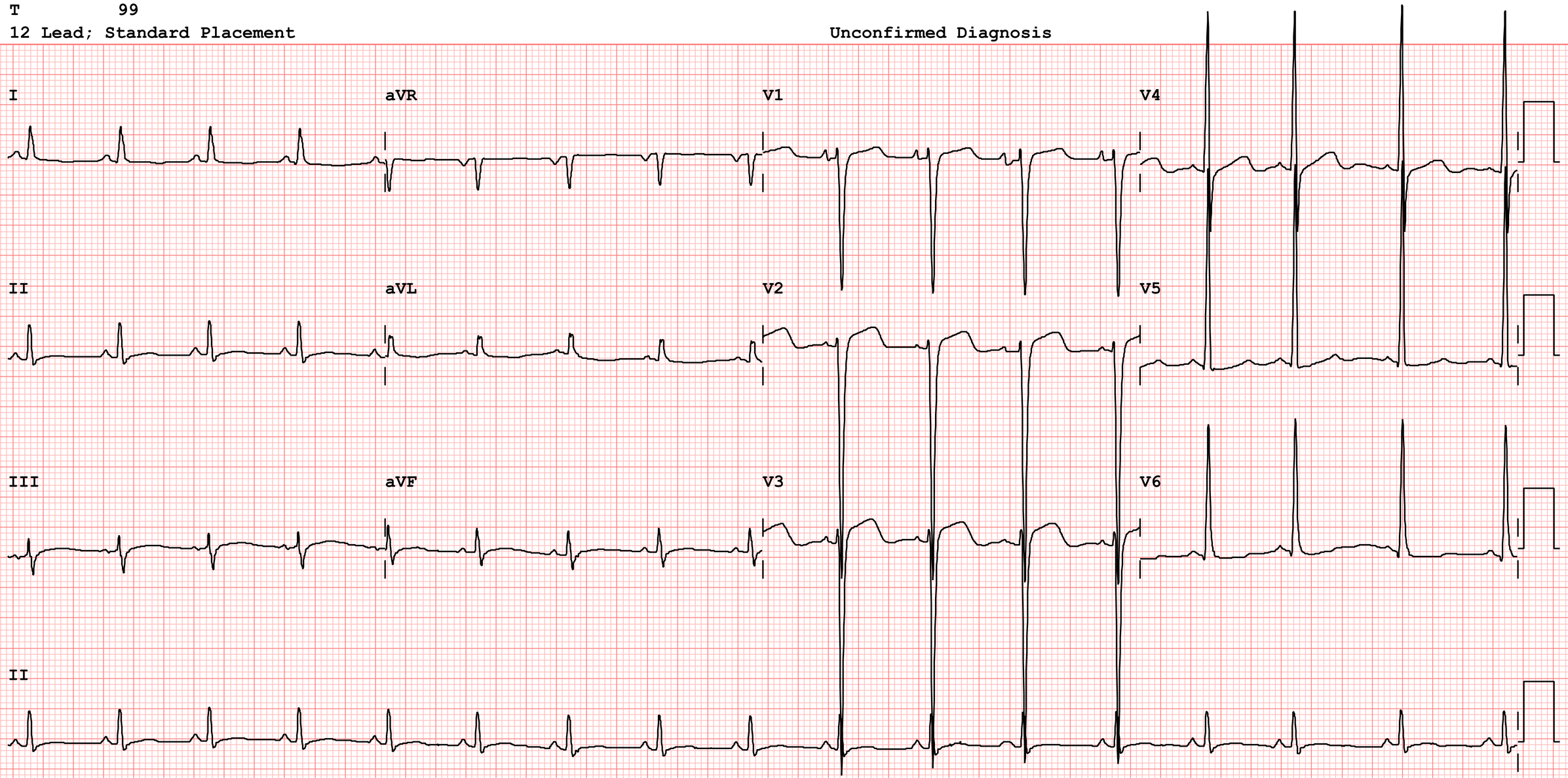
ARISHAM NARSAIAH 14/09/2020 11:21:10

60 Years Male SRINIVASA HEART CENTRE,HNK,WGL.

Rate	100	. SINUS TACHYCARDIA.....rate> 99
RR	600	. ATRIAL PREMATURE COMPLEX.....SV complex w/ short R-R interval
PR	101	. PROBABLE LEFT ATRIAL ENLARGEMENT.....P >50mS, <-0.10mV V1
QRSD	95	. LVH WITH SECONDARY REPOLARIZATION ABNORMALITY.....multi-LVH criteria, abnrm ST-T
QT	356	. ANTERIOR ST ELEVATION, PROBABLY DUE TO LVH.....ST >0.20 mV in V1-V4 & LVH
QTcB	460	
QTcF	422	
--AXIS--		
P	27	
QRS	13	
T	99	

- ABNORMAL ECG -

12 Lead; Standard Placement Unconfirmed Diagnosis



Device: Speed: 25 mm/sec Limb: 10 mm/mV Chest: 10.0 mm/mV F 60~ 0.15-150 Hz 100B CL P?